

ISSN: 2767-0007

Five Rare Abdominal Wall Hernias in One Patient: A Case Report

Eijking HM^{1*} , Kool M^2 , Simons PCG^3 and Aarts F^2

¹Department of Medicine, Maastricht University, Maastricht, Netherlands

²Department of General Surgery, VieCuri Medical Center for North-Limburg, Venlo, Netherlands

³Department of Radiology, VieCuri Medical Center for North-Limburg, Venlo, Netherlands

 $\bullet \bullet \bullet \bullet \bullet$

*Corresponding author: Eijking HM, Department of Medicine, Maastricht University, PO Box: 616 6200 MD Maastricht, Netherlands.

E-mail: h.eijking@student.maastrichtuniversity.nl

.

Article Type: Case Report Compiled date: June 23, 2022 Volume: 3 Issue: 5 Journal Name: Clinical Case Reports Journal Publisher: Infact Publications LLC Journal Short Name: Clin Case Rep J Article ID: INF1000197 Copyright: © 2022 Eijking HM. This is an open access article distributed under the terms of the Creative Commons

article distributed under the terms of the Creative Commons Attribution 4.0 International License (CC BY-4.0).

• • • • •

Keywords: Abdominal wall hernias; Grynfeltt-Lesshaft hernia; Petit's hernia

• • • • •

Cite this article: Eijking HM, Kool M, Simons PCG, Aarts F. Five rare abdominal wall hernias in one patient: A case report. Clin Case Rep J. 2022;3(5):1–5.

Abstract

Diagnosing abdominal wall hernias remains challenging due to the occurrence of multiple symptoms. Only a few reports have been published describing the combination of rare abdominal wall hernias. We report the case of a 69-year-old woman with abdominal pain lasting three days. During diagnostic imaging using a CT scan, seven abdominal hernias were discovered. Although all individual hernias have been reported before, the combination of an umbilical hernia; a left femoral hernia; a bilateral high lumbar hernia (Grynfeltt-Lesshaft hernia); a left low lumbar hernia (Petit's hernia) and a bilateral arcuate line hernia in one patient has – to our knowledge – not been reported before. This report aims to increase the understanding of abdominal wall hernias and promote clinical studies.

Abbreviations

CT: Computer Tomography; MRI: Magnetic Resonance Imaging; COPD: Chronic Obstructive Pulmonary Disease; ICU: Intensive Care Unit; NIV: Non-Invasive Ventilation; TEP: Totally Extraperitoneal; TAPP: Transabdominal Pre-Peritoneal

Introduction

Abdominal wall hernias are common. In the United States, the prevalence is 1.7% for all ages and up to 4% for those over 45 years of age [1]. An abdominal wall hernia is defined as any protrusion of the intestine or other tissue through a weakness in the abdominal wall. This weakness could be congenital. However, during life, various factors can contribute to the development of this weakness, e.g., aging, obesity, pregnancy, surgery, and trauma. Traumatic hernias are not taken into account in this report, as well as internal abdominal hernias. The clinical presentation of abdominal wall hernias is not always clear because symptoms vary upon presentation. Therefore the diagnosis of internal abdominal hernias remains challenging for both clinicians and radiologists [2]. In the acute phase, a Computer Tomography (CT) scan is the key modality for assessing internal hernias [3,4]. Although abdominal wall hernias are commonly seen and described in the literature, it is not often that a patient presents with seven abdominal wall hernias. At least five can be appointed as rare.

Case Presentation

A 69-year-old woman presented with abdominal pain for three days at the emergency department. She had a medical history of chronic obstructive pulmonary disease (COPD) GOLD 4 due to smoking, vaginal uterus extirpation with anterior and posterior wall repair, and two pregnancies. One day prior to the presentation, the pain increased acutely and was still progressive during the presentation. The last defecation had been that morning. The

patient was nauseous but did not vomit. During an examination, an ill and septic patient was seen. Abdominal examination showed an "acute abdomen, "the punctum maximum of the pain was in the right lower quadrant. No herniations were objectified, and a Valsalva maneuver was not performed because of the septic profile of the patient. She was tachycardic (112/min) but normotensive (131/92 mmHg) with a temperature of 36.5 degrees. Furthermore, she was tachypneic (20/min) with a saturation of 93% with 3-liter oxygen (home dose).

Additional laboratory blood examination showed a leukocytosis (17.4*E9/L), an increased C-reactive protein (CRP) (455 mg/l), and a hemoglobin of 9.3 mmol/L. The arterial blood gas showed a pH of 7.33 with 0.9 mmol/l of lactate. Possible diagnoses were considered to include complicated diverticulitis, appendicitis, ileus, or intestinal ischemia.

For further diagnosis, a CT scan was performed (Figure 1a t/m 1e). Imaging of the abdomen showed a perforation of the sigmoid colon. However, the origin of the perforation was not clear on the CT scan. Additionally, multiple abdominal hernias were seen: an umbilical hernia (Figure 1c); a left femoral hernia (Figure 1d); a bilateral high lumbar hernia (Grynfeltt-Lesshaft hernia) (Figure 1a); a left low lumbar hernia (Petit's hernia) (Figure 1b) and a bilateral arcuate line hernia (Figure 1e). An abrupt change in caliber was visible at the level of the left femoral hernia, indicating incarceration. The air configuration could recognize the arcuate line hernia in the abdominal wall at the level of the arcuate line. The abdominal CT scan showed two other peculiarities (not of any significance to the topic, although interesting). The duodenum was located in the pelvis, and two diverticula were discovered. One diverticulum was located at the transition from the pars descendens of the duodenum towards the pars horizontalis and one shortly after the ligament of Treitz. Retrospectively, a previously performed CT scan (Figure 1f) already showed a herniated intestinal loop at the level of the arcuate line.

Due to the medical history and condition of the patient, the risks of an urgent laparotomy were extensively discussed with both patient and family. As a result, the patient opted for the surgical intervention, and a laparotomy was performed.

Preoperatively a perforation of the sigmoid at the level of the Petit's hernia (Figure 2a) was discovered. Although not visible on the abdominal CT scan, this perforation may have been caused by the incarceration of the intestine in Petit's hernia (Figure 2b). A sigmoid resection, according to Hartmann, was performed.

Postoperatively the patient was intubated and went to the Intensive Care Unit (ICU) for hemodynamic support. The support was phased out quickly, and the patient was detubated the day after surgery. In the event of an exacerbation of COPD, noninvasive ventilation (NIV) was started. However, one day later, the patient indicated that they no longer preferred NIV. After extensive consultation with the patient and her family, palliative care was

Discussion

A hernia is an abnormal protrusion from one anatomic space to another. The protruding parts generally contain a saclike structure formed by the membrane that naturally lines the cavity [5]. Abdominal hernias can be classified into the abdominal wall and internal varieties. In this report, the abdominal wall hernias are described. The traumatic abdominal wall hernias have not been taken into consideration.

Inquinal hernia is the most frequently diagnosed abdominal wall hernia (70%) and is more commonly seen in males than females [6]. The inquinal hernia can be divided into direct and indirect inguinal hernia. A direct inguinal hernia results from a defect in the posterior wall of the inguinal canal. It is medial to the inferior epigastric vessels-an indirect inguinal hernia results from a defect in the annulus internus. The content passes through the deep ring into the canal, lateral to the neurovascular bundle [7,8]. Surgical repair of an inquinal hernia is only recommended in the presence of complaints of incarceration due to the relatively small chance of incarceration (2.5%) and the relatively high chance of postoperative chronic pain. In the case of surgical repair, laparoscopic-endoscopic repair with either a totally extraperitoneal (TEP) or a transabdominal pre-peritoneal (TAPP) approach is preferred. In case of contraindications for laparoscopic-endoscopic repair, open repair according to the Lichtenstein technique is recommended [9].

Another type of abdominal wall hernia is the femoral hernia. Femoral hernias account for 10%–15% of all abdominal wall hernias. Femoral hernias are more common in females. However, inguinal hernias are more common compared to femoral hernias among females. The sac of a femoral hernia passes through the femoral canal, caudal to the inguinal ligament, and medial to the femoral vein [7]. Hernias often cause small-bowel obstruction, which is more common in femoral than inguinal hernias [8]. Due to the risk of incarceration, the laparoscopic-endoscopic repair is recommended [9]. Known risk factors for abdominal wall hernias include increased intra-abdominal pressure, for example, in patients with COPD [10].

The umbilical and epigastric hernias account for most of the other types of abdominal wall hernias. An umbilical hernia results from a defect of the umbilical ring, representing a defect in the linea alba. The linea alba is the collagenous part of the anterior abdominal wall. Abdominal wall distension due to increased abdominal pressure (i.e., due to pregnancy) or the deterioration of connective tissue may be responsible for the loss of mass over the umbilicus [11]. These hernias tend to be small and are more common in females. In females, obesity, pregnancy, and operative procedures have been shown to be risk factors for umbilical and inguinal hernias development. Hernias through the linea alba above the umbilicus are called epigastric hernias [12].

Clinical Case Reports Journal

The spigelian hernia is rare. No substantial difference has been reported in gender, although it has been shown that the incidence of Spigelian hernia is more frequent in females than in males [13]. The Spigelian hernia occurs due to a defect in the Spigelian fascia, the lateral edge of the rectus abdominis at the semilunar line. Risk factors for developing a Spigelian hernia are abnormal development of the semilunar and semicircular lines, obesity, increased intra-abdominal pressure, aging, and rapid weight loss [14]. The Spigelian hernia usually remains parietal and is therefore not always obvious during physical examination. In addition, due to a relatively small hernial orifice, there is a high chance of incarceration.

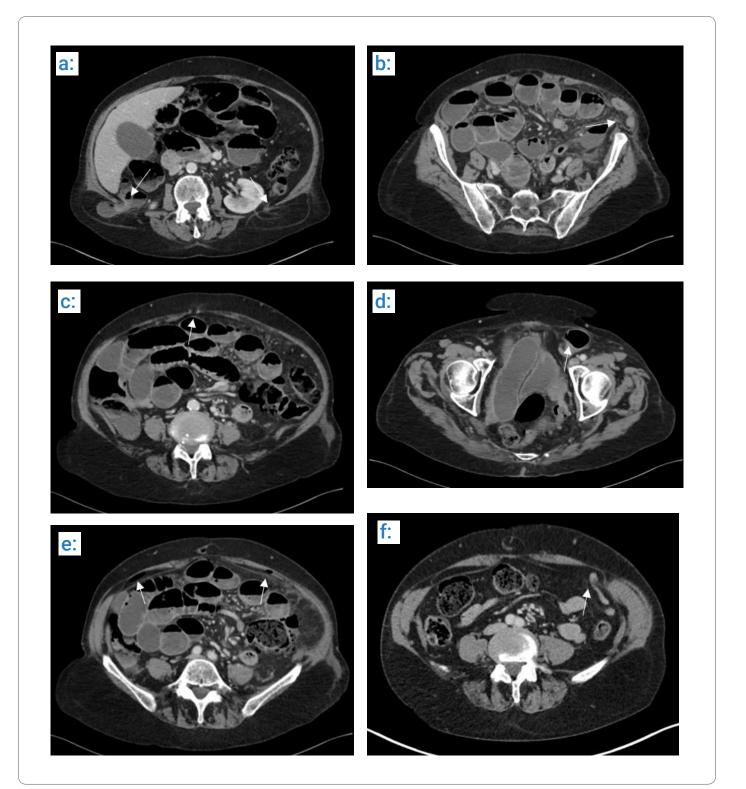

Figure 1: Abdominal hernias on a CT-abdomen. a: Grynfeltt-Lesshaft hernia. Axial portal phase CT image depicts protrusion of retroperitoneal fat through the superior lumbar triangle (white arrows). b: Left Petit's hernia. Axial portal phase CT image depicts protrusion of retroperitoneal fat through the inferior lumbar triangle (white arrow). c: Umbilical hernia. Axial portal phase CT image depicts a dilated small-bowel loop in the hernia (white arrow). e: Bilateral arcuate line hernia. Axial portal phase CT image depicts bilateral herniated intestinal loop at the level of the arcuate line. Axial portal phase CT image depicts a herniated intestinal loop at the level of the arcuate line (white arrow).

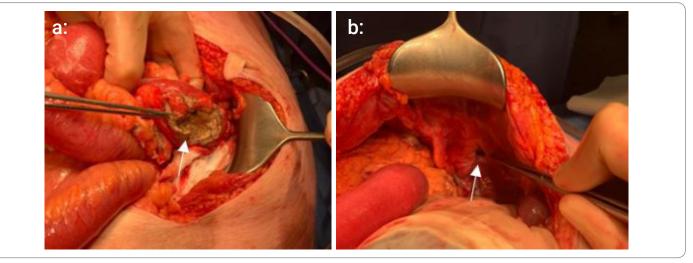

Figure 2: Peroperative findings. a: Perforated sigmoid (white arrow). b: Petit's hernia left surgery (white arrow).

Therefore, the surgical laparoscopic-endoscopic repair is recommended [15]. An arcuate line hernia, also called a fatty hernia, is a protrusion of intraperitoneal structures over the arcuate line. The arcuate line hernia is generally asymptomatic [16]. The arcuate line hernia can be classified into three different grades: bulging of intraperitoneal fat (grade 1); a substantial herniation of fat or intestinal loops (grade 2); or an evidently prominent hernia of abdominal structures (grade 3) [17,18].

Abdominal wall hernias are less commonly seen in the lumbar region than in the inguinal region. Lumbar hernias protrude through the superior and inferior lumbar triangles between the 12th rib and the iliac crest. These types of hernias are often a result of trauma or a complication from surgery. An Grynfeltt-Lesshaft hernia occurs in the superior lumbar triangle. The superior lumbar triangle is bounded superiorly by the 12th rib, the posterior lumbocostal ligament, and the serratus posterior inferior [19]. A Petit's hernia occurs in the inferior lumbar triangle. The inferior lumbar triangle is bounded posteriorly by the latissimus dorsi, anteriorly by the external oblique muscle, and inferiorly by the iliac crest [3,19]. The Grynfeltt-Lesshaft hernia occurs more commonly because the potential space from the superior lumbar triangle is larger than the inferior lumbar triangle [20].

Depending on the type of hernia and whether incarceration is present, abdominal hernia reduction and repair should be performed. Often the reduction can be carried out at the emergency department. Due to the potential for incarceration, Spigelian and lumbar hernias require surgical repair [21,22]. Currently, there is no preferred surgical repair technique due to the low incidence of lumbar hernias [23].

Conclusion

Although all individual hernias have been reported before, the combination of an umbilical hernia, a left femoral hernia; a bilateral high lumbar hernia (Grynfeltt-Lesshaft hernia); a left low lumbar hernia (Petit's hernia) and a bilateral arcuate line hernia in one patient is unique. However, despite the risk factors of smoking

and increased intra-abdominal pressure due to chronic obstructive pulmonary disease (COPD) GOLD 4, it cannot be excluded that this patient was suffering from an underlying collagen disease. In patients with COPD, more attention should be paid to abdominal hernias. Further research is warranted to know whether it is necessary to lower the threshold for operation of the abdominal hernias in these patients.

Conflict of Interest

The authors declare no potential conflicts of interest with respect to the research, authorship, and/or publication of this article. Informed consent was obtained for this publication.

References

- Beadles CA, Meagher AD, Charles AG. Trends in emergent hernia repair in the United States. JAMA Surg. 2015; 150(3):194–200.
- Gore RM, Levine MS. Textbook of gastrointestinal radiology. 3rd. ed. USA: Saunders/Elsevier; 2008.
- Aguirre DA, Santosa AC, Casola G, Sirlin CB. Abdominal wall hernias: imaging features, complications, and diagnostic pitfalls at multi-detector row CT. Radiographics. 2005;25(6):1501–1520.
- Shadbolt CL, Heinze SB, Dietrich RB. Imaging of groin masses: inguinal anatomy and pathologic conditions revisited. Radiographics. 2001;21(suppl_1): S261–S271.
- Lassandro F, Iasiello F, Pizza NL, Valente T, di Santo Stefano MLM, Grassi R, et al. Abdominal hernias: Radiological features. World J Gastrointest Endosc. 2011;3(6):110–117.
- Dabbas N, Adams K, Pearson K, Royle Gt. Frequency of abdominal wall hernias: is classical teaching out of date? JRSM Short Rep. 2011;2(1):5.
- Toms AP, Cash CCJ, Fernando B, Freeman AH. Abdominal wall hernias: a cross-sectional pictorial review. Semin Ultrasound CT MR. 2002;23(2):143–155.
- 8. Murphy KP, O'Connor OJ, Maher MM. Adult abdominal hernias. AJR Am J Roentgenol. 2014;202(6):W506–W511.

- 9. Federatie Medisch Specialisten. Liesbreuk bij volwassenen. Netherlands: Federatie Medisch Specialisten; 2020.
- Liu X, Zheng G, Ye B, Chen W, Xie H, Zhang T. Risk factors for surgical opportunity in patients with femoral hernia: A retrospective cohort study. Medicine (Baltimore). 2018;97(34):e11826.
- Velasco M, Garcia-Ureña MA, Hidalgo M, Vega V, Carnero FJ. Current concepts on adult umbilical hernia. Hernia. 1999;3(4): 233–239.
- Liem MS, van der Graaf Y, Zwart RC, Geurts I, van Vroonhoven TJ. Risk factors for inguinal hernia in women: a casecontrol study. The Coala Trial Group. Am J Epidemiol. 1997;146(9):721–726.
- Chaouch MA, Nacef K, Chaouch A, Khalifa MB, Boudokhane M. A Spigelian hernia: single-center experience in an uncommon hernia. Int J Abdom Wall Hernia Surg. 2019;2:59–62.
- Martin M, Paquette B, Badet N, Sheppard F, Aubry S, Delabrousse E. Spigelian hernia: CT findings and clinical relevance. Abdom Imaging. 2013;38(2):260–264.
- Spangen L. Spigelian hernia. World J Surg. 1989;13(5):573– 580.
- Von Meyenfeldt EM, van Keulen EM, Eerenberg JP, Hendriks ER. The linea arcuata hernia: a report of two cases. Hernia. 2010;14(2):207–209.

- 17. Abasbassi M, Hendrickx T, Caluwé G, Cheyns P. Symptomatic linea arcuata hernia. Hernia. 2011;15(2):229–231.
- Bloemen A, Kranendonk J, Sassen S, Bouvy ND, Aarts F. Incidence of arcuate line hernia in patients with abdominal complaints: radiological and clinical features. Hernia. 2019;23(6):1199–1203.
- Ploneda-Valencia CF, Cordero-Estrada E, Castañeda-González LG, Sainz-Escarrega VH, Varela-Muñoz O, De la Cerda-Trujillo LF, et al. Grynfelt-Lesshaft hernia a case report and review of the literature. Ann Med Surg (Lond). 2016;7:104–106.
- 20. Harmouch M, Le Blanc KA. Lumbar Hernia. In: Robotic Assisted Hernia Repair. Springer; 2019. p. 383–397.
- 21. Sabiston DC, Jr Townsend CM. Sabiston textbook of surgery: the biological basis of modern surgical practice. Philadelphia: Elsevier Saunders; 2001.
- 22. Abi-Haidar Y, Sanchez V, Itani KMF. Risk factors and outcomes of acute versus elective groin hernia surgery. J Am Coll Surg. 2011;213(3):363–369.
- Moreno-Egea A, Alcaraz AC, Cuervo MC. Surgical options in lumbar hernia: laparoscopic versus open repair. A long-term prospective study. Surgical innovation. 2013;20(4):331–344.